

# TELEPHONE MESSAGE

Date 11-12-73

For Dr. J.

From Walter Scott

Their No. UN28558 Time Rec'd 10 AM

Remarks: Please call

Dr Gent

- chipped jaw tooth on right

- chain around neck -

- wrist watch - 1 inef WB

Mark Steven Scott wm19 dis. 4-20-72 <sup>17 1/2</sup> d.o.b. 7-26-54 6' 160-170 lb.

Walter Tom Scott - father un-2-8558 ~~Orange~~ blond <sup>approx</sup> ~~approx~~ shoulder length hair.

no broken bones - no dental work

Fingerprinted by H.P.D. for carrying 4" knife approx. 1970

Dr. Waller - Durham Clinic family physician.

was shot by David Brooks in the leg with a pellet gun approx. 2 or 3 years ago. Heights Hospital

no knowledge of clothing. <sup>usually wear</sup> (short sleeve knit shirts & blue jeans, desert boots 10 1/2 D size)

Heights H.N.  
has a release.



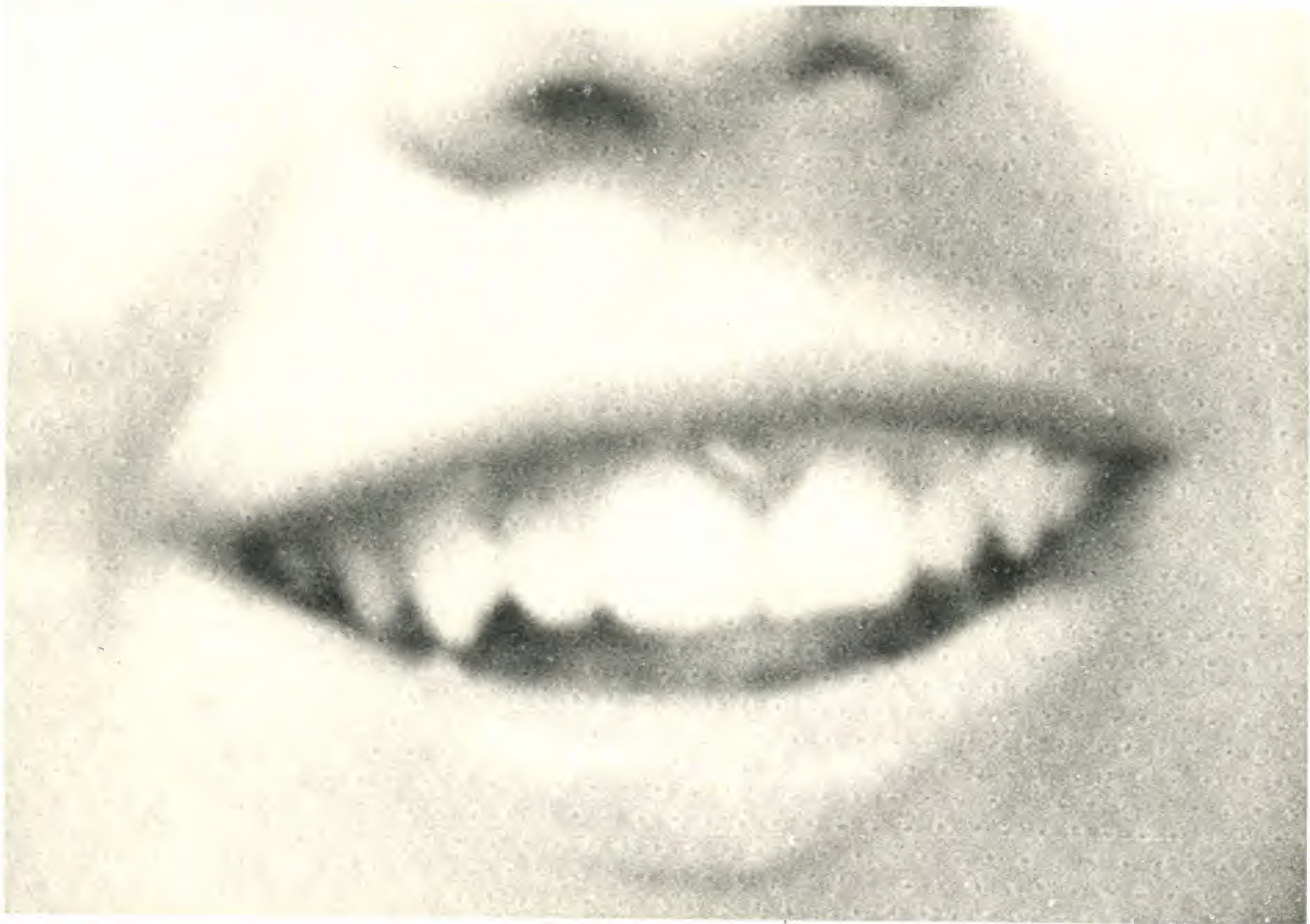

6-20-25  
in contact with [unclear]  
[unclear] health.

~~73-3350~~

~~KNOWN PART OF RUSTY BRANCH~~

ST. JOSEPH HOSPITAL  
DEPT. OF AUDIO-VISUAL  
1919 LA BRANCH  
HOUSTON, TEXAS 77002  
PHOTO NO. 8428 # 26A